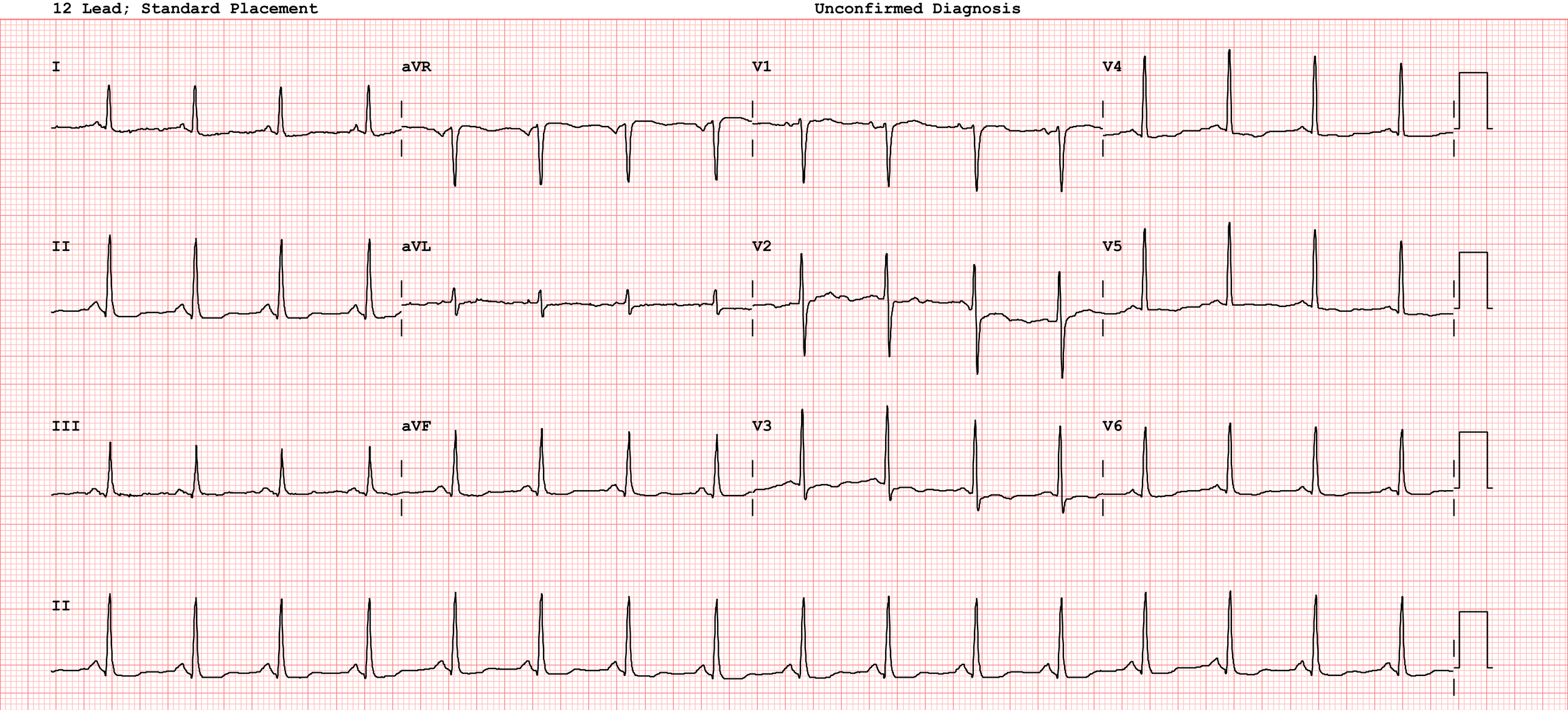
PAMU VIJAYA 23/08/2020 10:45:37

50 Years Female SRINIVASA HEART CENTRE,HNK,WGL.

Rate	98	. SINUS RHYTHM	normal P axis, V-rate 50- 99
RR	612	. BORDERLINE SHORT PR INTERVAL	PR int <120mS
PR	119	. BORDERLINE REPOLARIZATION ABNORMALITY	ST dep & abnormal T
QRSD	77		
QT	280		
QTcB	358		
QTcF	330		
--AXIS--			
P	57		
QRS	57		
T	-82		

- BORDERLINE ECG -

12 Lead; Standard Placement Unconfirmed Diagnosis



Device: Speed: 25 mm/sec Limb: 10 mm/mV Chest: 10.0 mm/mV F 60~ 0.15-150 Hz 100B CL P?